ABA: 293036

GP

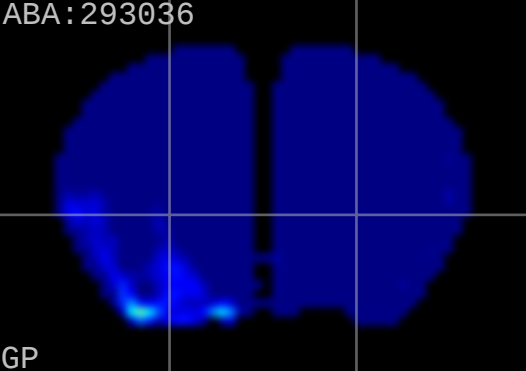

A coronal brain scan image, likely a PET or SPECT scan, showing a blue highlighted region in the left hemisphere. The image is overlaid with a white grid. The text 'ABA: 293036' is in the top left corner, and 'GP' is in the bottom left corner, indicating the Globus Pallidus region.