ABA: 323828

ventral S

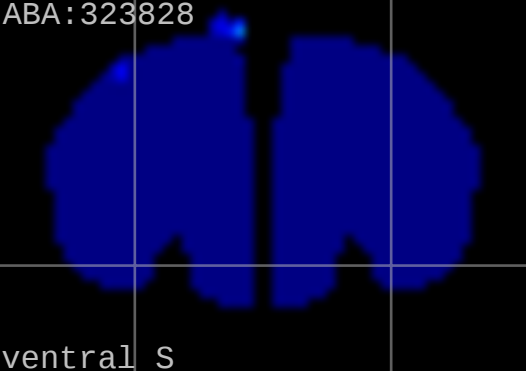

A coronal brain slice with a blue highlighted region in the dorsal area. A vertical line runs down the center of the brain, and a horizontal line runs across the middle. The text 'ABA: 323828' is in the top left, and 'ventral S' is in the bottom left.