

ABA:513018

S0



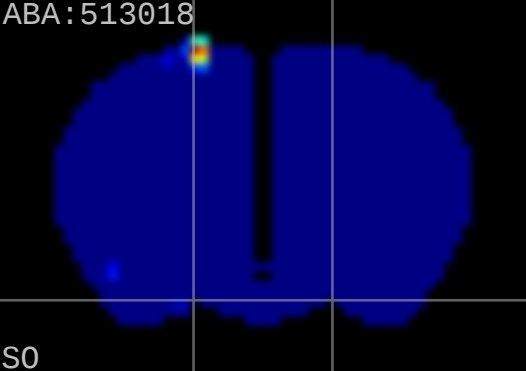

This is a brain scan image, likely an axial slice, showing a localized area of high activity in the left hemisphere. The activity is represented by a color scale from blue (low) to red (high). A vertical line is drawn through the center of the brain, and a horizontal line is drawn across the middle. The text 'ABA:513018' is in the top left corner, and 'S0' is in the bottom left corner.