ABA:67792202

DM



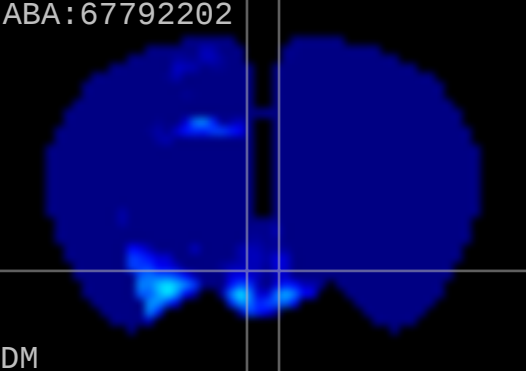

The image is a coronal brain scan, likely a PET or SPECT scan, showing a cross-section of the brain. A white crosshair is centered on the image. A blue highlighted region is visible in the lower-left quadrant, indicating a specific area of interest. The text 'ABA:67792202' is in the top-left corner, and 'DM' is in the bottom-left corner.