ABA:67814217

VPM/VPL

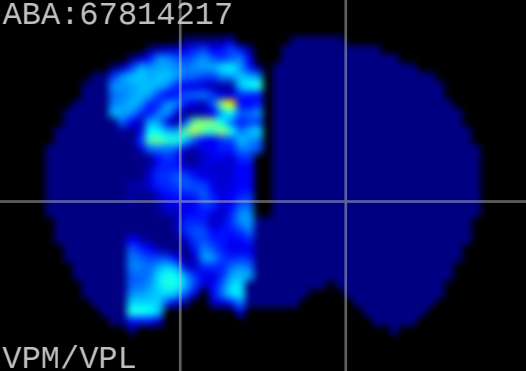

A brain scan image, likely a PET or SPECT scan, showing a localized area of high activity (yellow/red) in the left hemisphere, likely corresponding to the VPM/VPL region. The image is overlaid with a grid.