ABA:67978388

LH

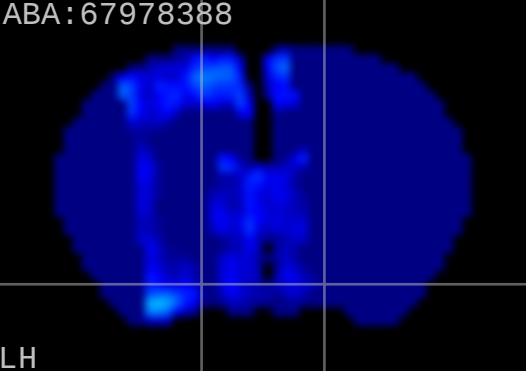

A coronal brain scan image, likely a PET or SPECT scan, showing a blue highlighted region in the left hemisphere. The image is overlaid with a white crosshair. The text "ABA:67978388" is in the top left corner, and "LH" is in the bottom left corner.