ABA: 68191492

S0

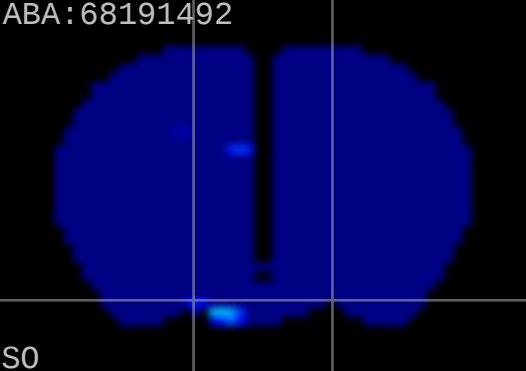

A blue brain scan image, possibly an MRI or PET scan, showing a cross-section of a brain. The image is predominantly blue with some lighter blue areas indicating higher intensity or activity. A vertical white line runs down the center of the image, and a horizontal white line runs across the middle. The intersection of these lines is at the bottom center of the image. The text "ABA: 68191492" is in the top left corner, and "S0" is in the bottom left corner.