ABA: 68301664

ventral S

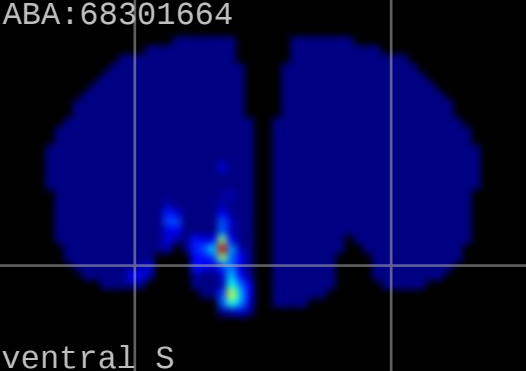

A brain scan image, likely an fMRI or PET scan, showing a cross-section of a brain. The image is predominantly blue, representing low activity, with a small, localized area of high activity (red/yellow) in the ventral region. The image is labeled 'ABA: 68301664' at the top and 'ventral S' at the bottom.