ABA: 68522308

A posterior

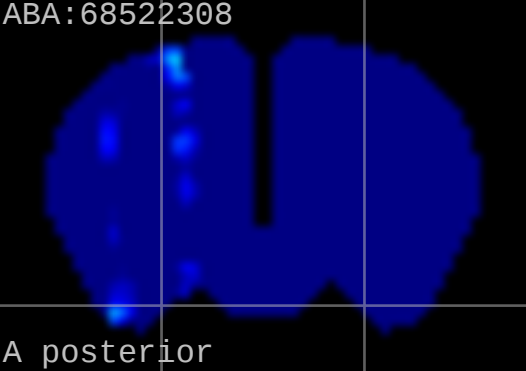

The image displays a brain scan, likely an axial slice, with a blue highlighted region. The brain is centered, and the blue area is located in the upper left quadrant of the brain slice. A vertical line and a horizontal line intersect at the center of the brain, dividing it into four quadrants. The text 'ABA: 68522308' is at the top left, and 'A posterior' is at the bottom left.