ABA: 68545003

VMH

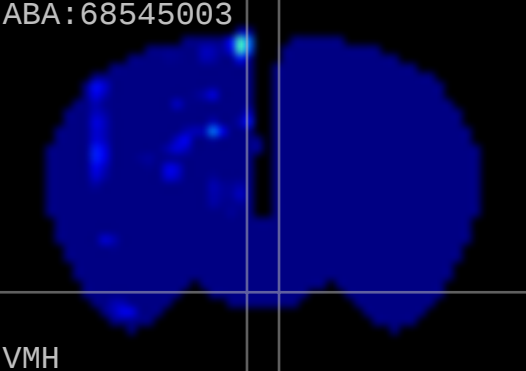

A coronal brain scan image, likely a PET or SPECT scan, showing a cross-section of the brain. The image is predominantly black, with a large, irregularly shaped blue region on the left side, indicating areas of increased radiotracer uptake. A vertical white line runs down the center of the image, representing the midline. The text 'ABA: 68545003' is located in the top left corner, and 'VMH' is in the bottom left corner.