ABA: 68637551

LH



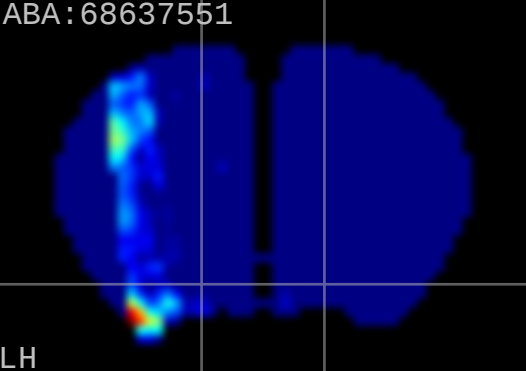

This is a coronal brain scan image, likely a PET or SPECT scan, showing a localized area of high activity in the left hemisphere. The image is color-coded, with blue representing low activity and yellow/red representing high activity. A vertical line and a horizontal line intersect at the center of the brain. The label 'ABA: 68637551' is in the top left corner, and 'LH' is in the bottom left corner.