ABA: 68667443

CPu medial



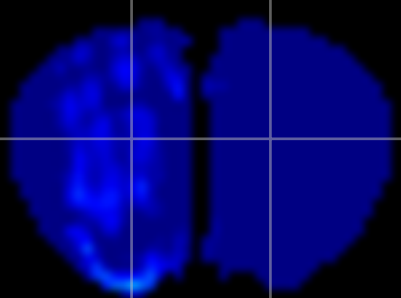

A coronal slice of a human brain showing functional activation in the medial Caudate Putamen (CPu). The activation is represented by a blue color map, with the most intense areas appearing in a lighter blue. The brain is divided into four quadrants by a horizontal and a vertical white line. The text 'ABA: 68667443' is in the top left, and 'CPu medial' is in the bottom left.