ABA: 6866772

Cb lobe

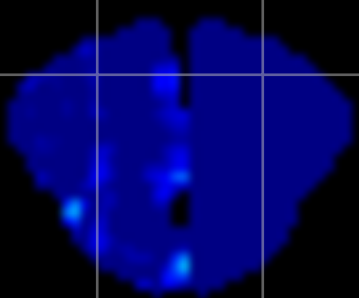

A brain scan image, possibly a PET or SPECT scan, showing a cross-section of a brain. A central region is highlighted in blue, indicating areas of increased metabolic activity or blood flow. The image is overlaid with a white grid. The text 'ABA: 6866772' is in the top left, and 'Cb lobe' is in the bottom left.