ABA: 68668072

S0



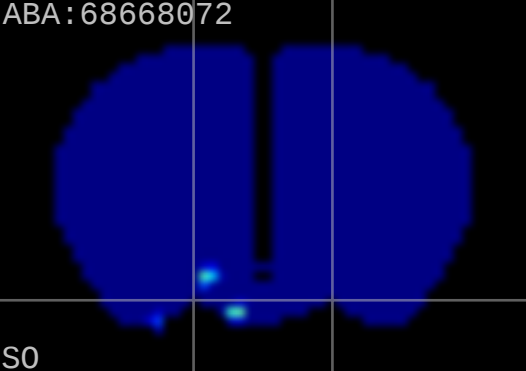

The image displays a blue brain scan, likely an MRI or PET scan, showing a cross-section of a brain. A white grid is overlaid on the image, with a vertical line and a horizontal line intersecting at the center. The text 'ABA: 68668072' is located in the top left corner, and 'S0' is in the bottom left corner. The brain scan shows a central dark region, possibly a ventricle or a lesion, and several bright spots indicating areas of high activity or contrast. The overall image is in shades of blue and black.