ABA: 68745209

A anterior

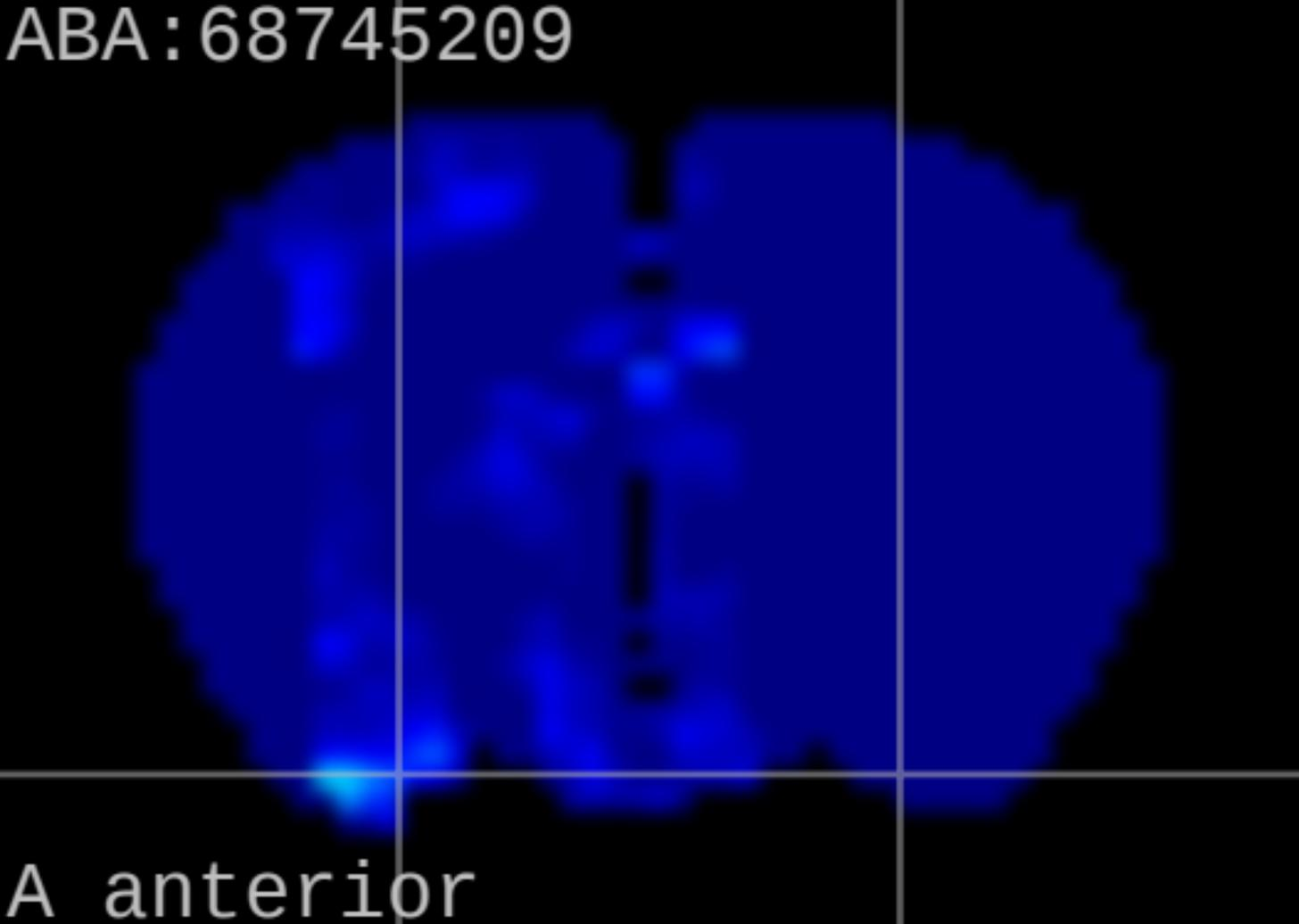

An axial brain scan image showing a cross-section of the brain. The image is predominantly blue, with a central vertical line and a horizontal line intersecting at the center. The text "ABA: 68745209" is located at the top left, and "A anterior" is at the bottom left.