ABA: 68745402

Pn

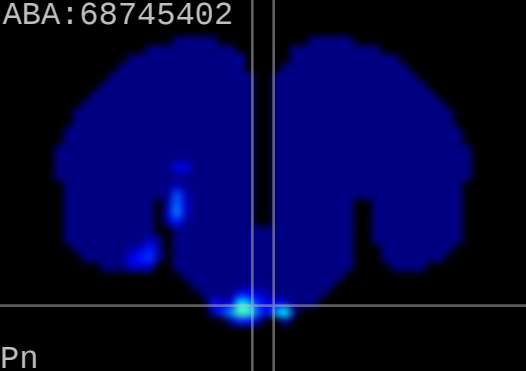

A blue brain scan image, likely a PET or SPECT scan, showing a coronal cross-section of a brain. The image is centered on a vertical white line, with a horizontal white line intersecting it. A bright blue spot is visible at the intersection of the two lines, indicating a region of high activity or concentration. The rest of the brain is shown in a lighter blue color.