ABA: 68745582

Pn



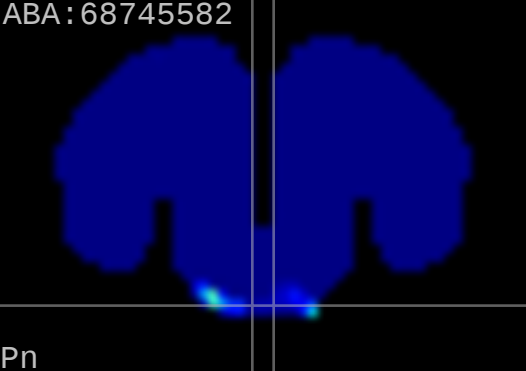

The image displays a brain scan, likely a PET or SPECT scan, showing two hemispheres. The scan is predominantly blue, indicating low activity, with some green and yellow highlights at the bottom center, suggesting areas of increased activity. The text 'ABA: 68745582' is in the top left and 'Pn' is in the bottom left.