ABA: 68845203

CA1

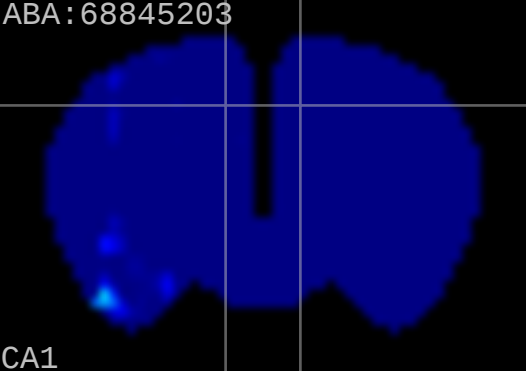

A brain scan image, likely a PET or SPECT scan, showing a cross-section of the brain. The image is predominantly black, with a large, irregularly shaped blue region on the left side, indicating areas of increased metabolic activity or tracer uptake. This region is labeled 'CA1' in the bottom left corner. The image is overlaid with a white grid consisting of a horizontal line and two vertical lines. In the top left corner, the text 'ABA: 68845203' is displayed.