ABA: 68861954

VA/VL

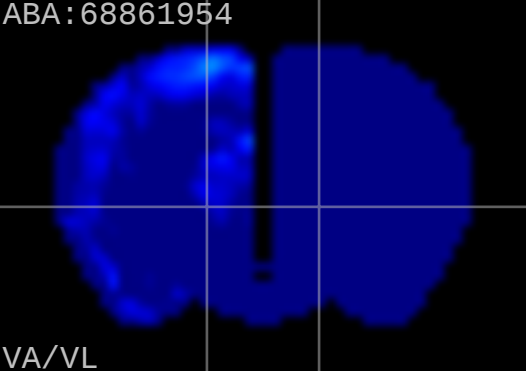

A coronal brain scan image, likely a PET or SPECT scan, showing a blue highlighted region in the left hemisphere. The image is overlaid with a white crosshair. The text 'ABA: 68861954' is in the top left and 'VA/VL' is in the bottom left.