ABA: 68924431

DM

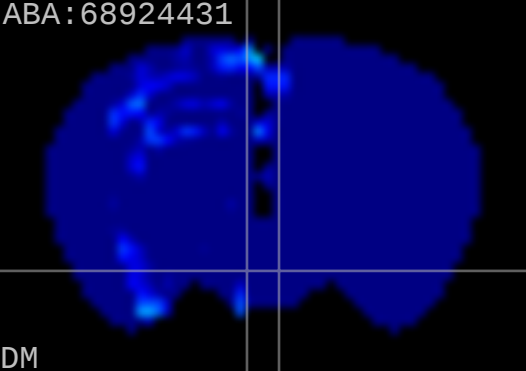

A brain scan image, likely a PET or SPECT scan, showing a cross-section of a brain. The image is predominantly blue, with some lighter blue and white areas indicating higher activity or concentration. A vertical white line runs down the center of the image, and a horizontal white line runs across the middle, intersecting at the center. The text "ABA: 68924431" is in the top left corner, and "DM" is in the bottom left corner.