ABA: 68924697

A anterior

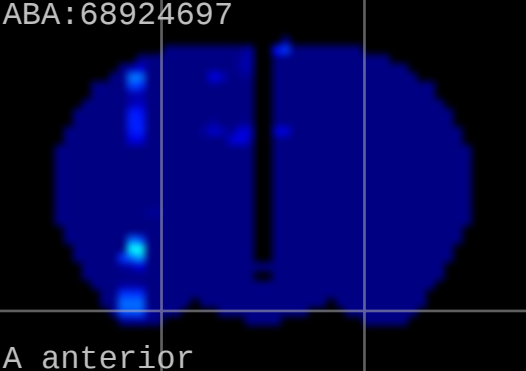

A PET scan image of a human brain in axial view. The image shows a blue-colored region of activity, likely representing a specific functional area. The image is overlaid with a white grid. The text "ABA: 68924697" is in the top left, and "A anterior" is in the bottom left.