ABA: 68924709

VTA

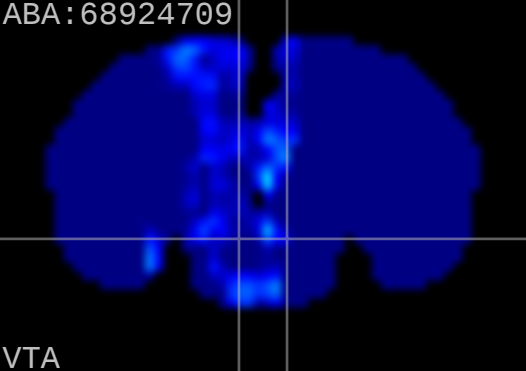

A coronal brain scan image, possibly a PET or SPECT scan, showing a blue highlighted region in the midbrain area, likely the VTA. The image is overlaid with a white crosshair.