ABA: 69015164

CPu medial



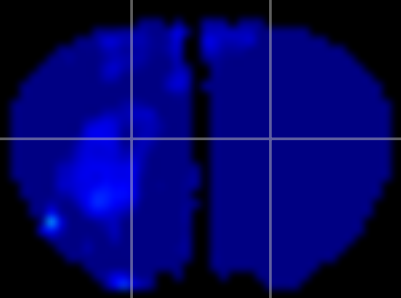

The image displays a medial view of a brain scan. A blue highlighted region is visible in the left hemisphere, primarily in the posterior and lateral areas. The brain is overlaid on a black background with a white crosshair grid. The text 'ABA: 69015164' is in the top left, and 'CPu medial' is in the bottom left.