ABA: 69080730

DM

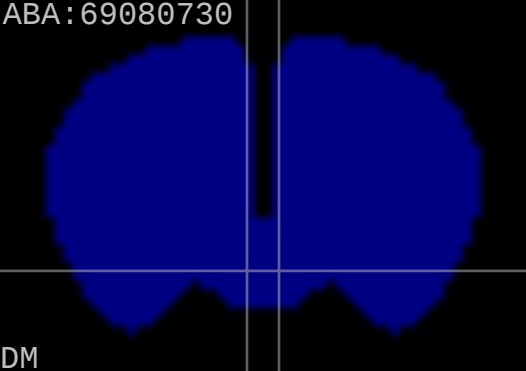

The image shows a blue brain scan, likely a PET or SPECT scan, with a vertical line down the center and a horizontal line across the middle. The brain is shown in a coronal or axial view. The label 'ABA: 69080730' is in the top left corner, and 'DM' is in the bottom left corner.