ABA: 69113518

Arc

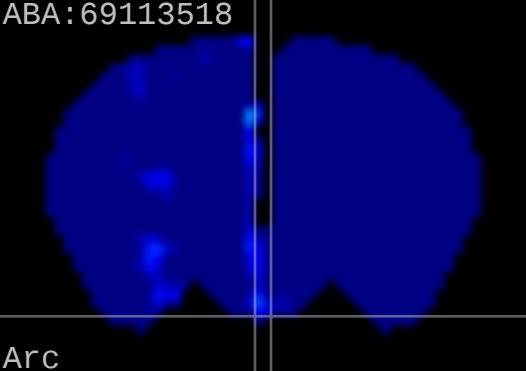

The image displays a coronal cross-section of a brain. A vertical white line runs down the center, representing the midline. A horizontal white line intersects this midline, indicating a specific slice level. On the left side of the image (patient's right), there is a large, irregularly shaped area highlighted in a bright blue color. This area appears to be within the cerebral hemisphere. The rest of the brain tissue is shown in grayscale, and the background is black.