ABA: 69113937

A anterior

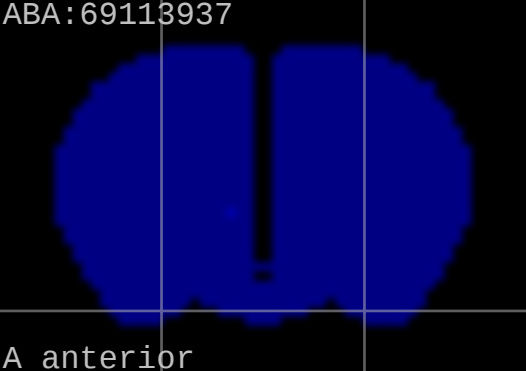

A blue brain scan image, likely a coronal section, showing the internal structure of a brain. A vertical white line runs down the center, and a horizontal white line runs across the middle, intersecting at the center. The brain tissue is represented in a solid blue color against a black background.