ABA: 69236694

IC

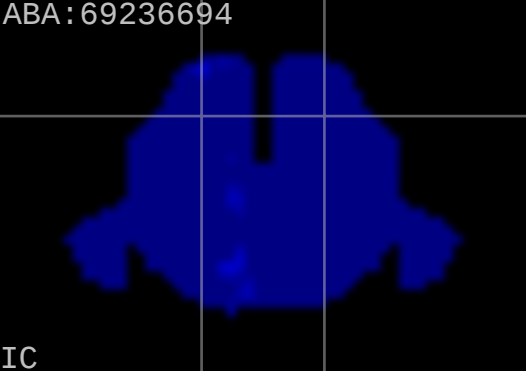

A blue brain scan image, likely a coronal slice, showing internal structures. A white crosshair is overlaid on the image, with a vertical line and a horizontal line intersecting at the center. The brain tissue is represented in a solid blue color against a black background.