ABA: 69262251

ventral S

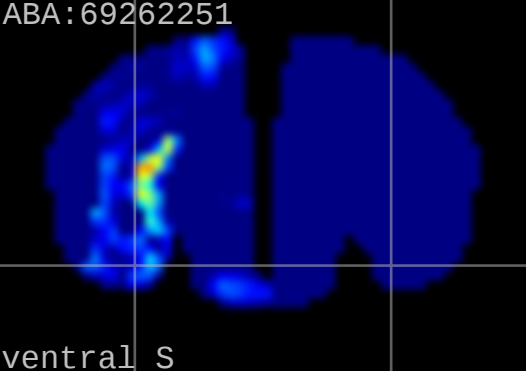

A brain scan image, likely an fMRI or PET scan, showing a cross-section of the brain. The image is predominantly blue, indicating low activity, with a small, localized area of high activity (yellow/orange) on the left side. The image is labeled 'ABA: 69262251' at the top and 'ventral S' at the bottom left.