ABA: 69262322

VA/VL

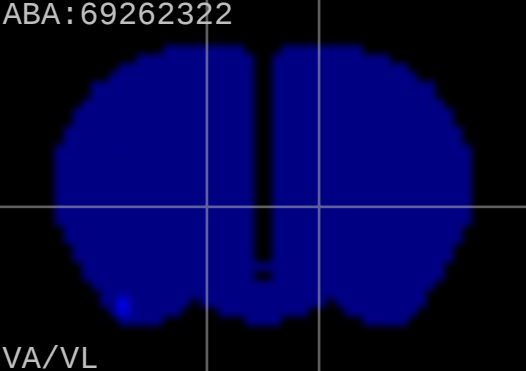

A coronal brain scan image, likely a PET or SPECT scan, showing a blue highlighted region in the left hemisphere. The image is overlaid with a white grid consisting of a vertical line and a horizontal line. The text "ABA: 69262322" is in the top left, and "VA/VL" is in the bottom left.