

ABA: 69352762

Cb lobe

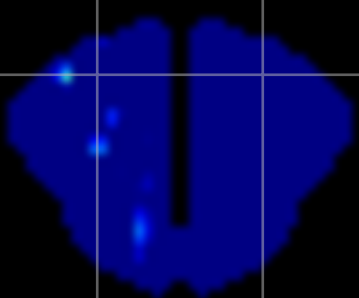

A coronal brain scan image, likely from a PET or SPECT study, showing a blue highlighted region in the left hemisphere. The image is overlaid with a white crosshair. The text 'ABA: 69352762' is in the top left, and 'Cb lobe' is in the bottom left. The blue region is located in the posterior part of the brain, possibly corresponding to the cerebellum or occipital lobe.