ABA: 69407941

Cb lobe

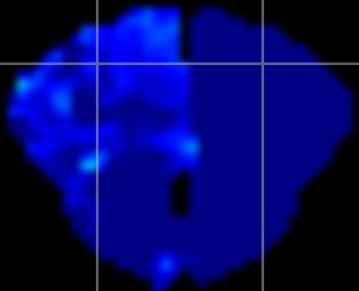

A coronal brain scan image with a blue highlighted region in the left hemisphere, labeled 'Cb lobe'. The image is overlaid with a white crosshair.