ABA: 69529286

CPu medial



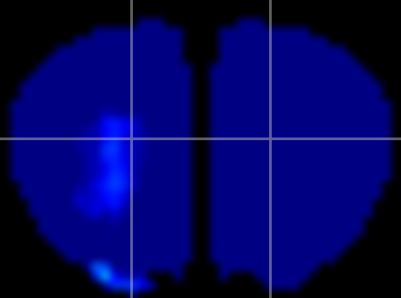

The image displays a medial view of a brain scan. A blue highlighted region is visible in the left hemisphere, specifically in the area corresponding to the CPu medial. The brain is shown in a coronal or sagittal-like section, with the blue area indicating a specific region of interest. The text 'ABA: 69529286' is located at the top left, and 'CPu medial' is at the bottom left.