ABA: 69549639

SC



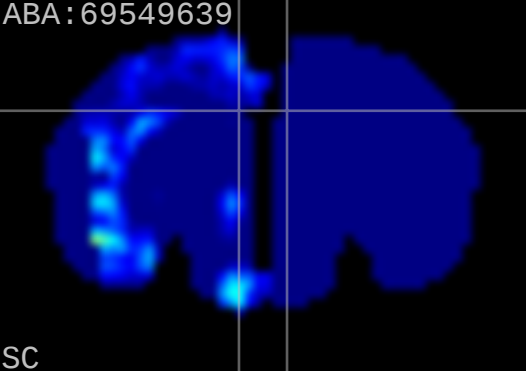

The image displays a brain scan, likely an fMRI or PET scan, showing a cross-section of a brain. The image is divided into four quadrants by a vertical and a horizontal line. The left side shows a complex pattern of blue and yellow, while the right side is mostly blue. The bottom left corner is labeled 'SC'.