ABA: 69608058

LH

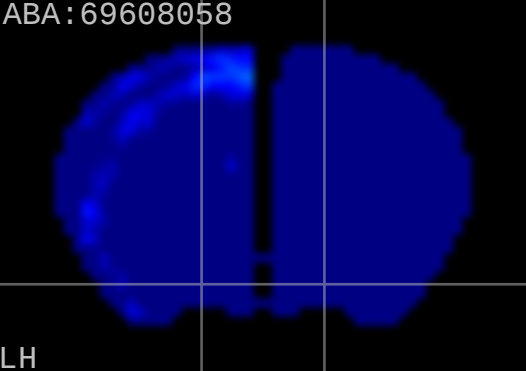

A coronal brain scan image, likely an MRI or PET scan, showing a cross-section of the brain. The image is predominantly black, with a blue highlighted region in the left hemisphere (viewer's left). The blue region is concentrated in the upper part of the brain, possibly indicating a specific area of interest or pathology. The image is divided into four quadrants by a vertical and a horizontal white line. The text 'ABA: 69608058' is in the top left, and 'LH' is in the bottom left.