ABA: 69671720

ME



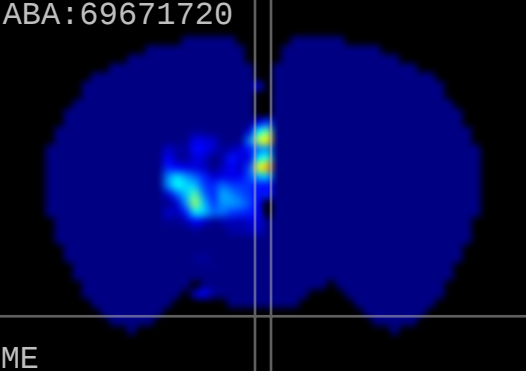

This is a coronal PET scan of a human brain. The image shows a cross-section of the brain with a color scale where blue represents low metabolic activity and yellow/green represents high metabolic activity. A prominent focal area of increased activity is visible in the left hemisphere, near the center. The right hemisphere shows relatively uniform, low-level activity. A vertical line is drawn through the center of the brain, and a horizontal line is drawn across the bottom of the image.