ABA: 69672778

ventral S

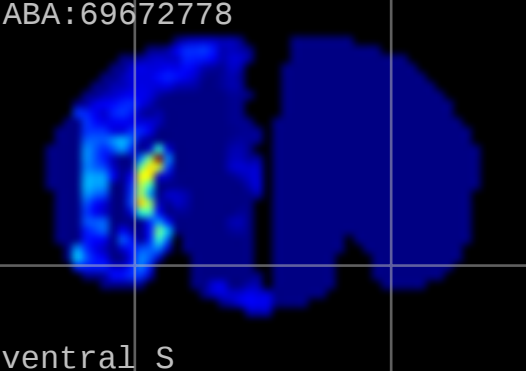

A coronal brain scan image, likely a PET or SPECT scan, showing a localized area of high activity (yellow/red) in the left hemisphere, with the rest of the brain in blue. The image is labeled 'ABA: 69672778' at the top and 'ventral S' at the bottom left.