ABA: 69734971

VMH



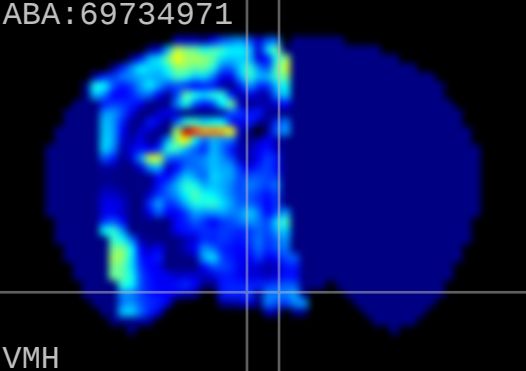

The image is a coronal brain scan, likely a PET or SPECT scan, showing a cross-section of the brain. The image is color-coded, with blue representing low intensity and yellow/red representing high intensity. A vertical white line is drawn through the center of the brain, and a horizontal white line is drawn across the middle. The text 'ABA: 69734971' is in the top left, and 'VMH' is in the bottom left.