ABA: 69735855

A posterior

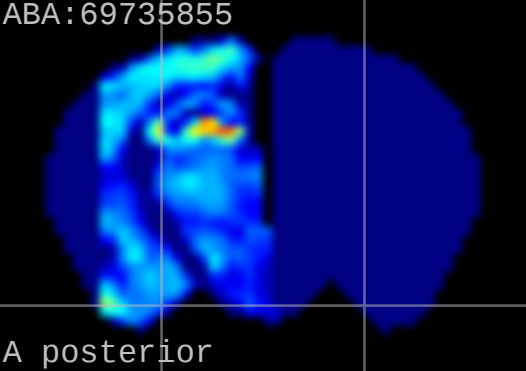

A brain scan image, likely a PET or SPECT scan, showing a cross-section of the brain. The image is predominantly blue, indicating low activity, with a small, localized area of high activity (yellow/red) in the left hemisphere. The image is labeled 'ABA: 69735855' at the top and 'A posterior' at the bottom.