ABA: 69735986

VA/VL

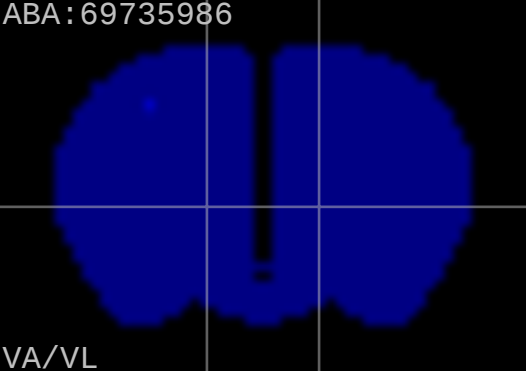

A coronal brain scan image, likely from a PET or SPECT study, showing a cross-section of the brain. The image is predominantly black, with a large, irregularly shaped blue region in the left hemisphere (viewer's right) indicating areas of increased metabolic or perfusion activity. A white crosshair is overlaid on the image, with a vertical line passing through the center and a horizontal line passing through the middle of the brain. The text 'ABA: 69735986' is located in the top left corner, and 'VA/VL' is in the bottom left corner.