ABA: 69817085

LH

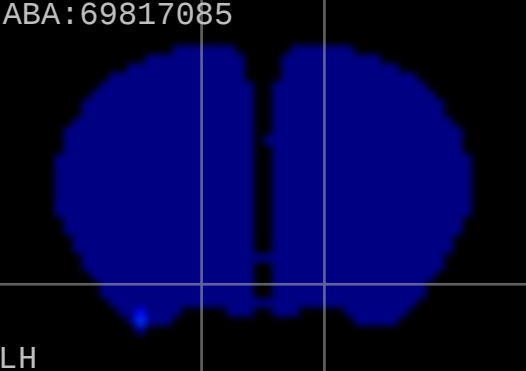

A coronal brain scan image, likely an MRI, showing a cross-section of the brain. The image is predominantly black, with a large, irregularly shaped blue region in the center, representing a specific area of interest or a lesion. The blue region is roughly symmetrical but has some internal variations in intensity. A white grid is overlaid on the image, consisting of a vertical line and a horizontal line that intersect at the center. The text 'ABA: 69817085' is located in the top left corner, and 'LH' is in the bottom left corner.