ABA: 69838541

M



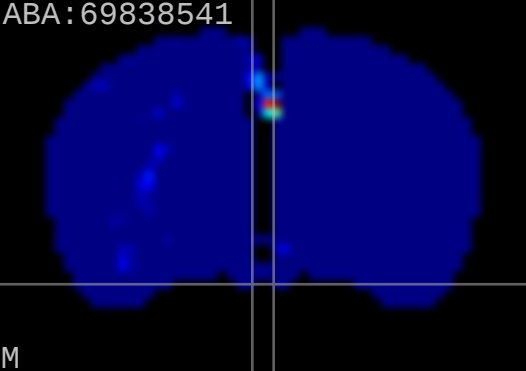

The image displays a brain scan, likely a PET or SPECT scan, showing a cross-section of a brain. A central region of high activity is visible, colored in red and yellow, indicating a focal point of interest. This central region is surrounded by a larger area of lower activity, colored in blue. The image is overlaid with a white crosshair, which divides the brain into four quadrants. The text 'ABA: 69838541' is visible in the top left corner, and the letter 'M' is visible in the bottom left corner.