ABA:70231306

Hb

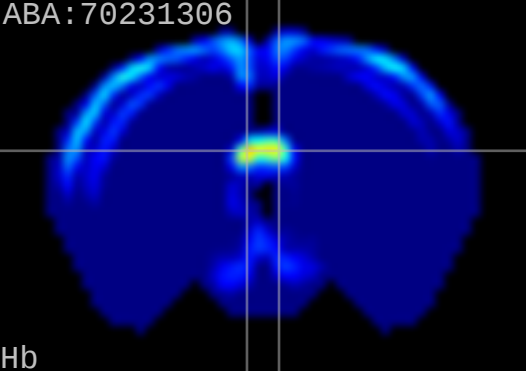

A brain scan image, likely a PET or SPECT scan, showing a cross-section of a brain. The image is predominantly blue and green, with a central area of high intensity (yellow and red) indicating a focal lesion or area of increased metabolic activity. The image is labeled 'ABA:70231306' at the top and 'Hb' at the bottom left.