ABA:70300288

VMH



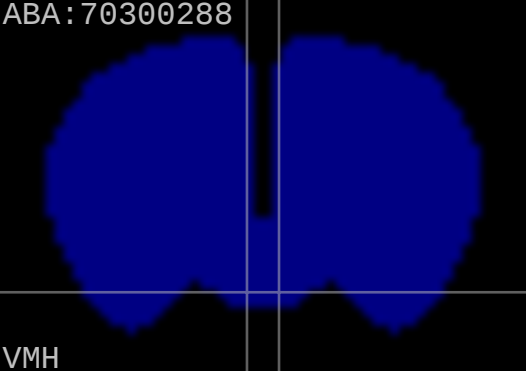

This image shows a coronal section of a brain. A specific region, the ventral medial hypothalamus (VMH), is highlighted in blue. The brain is centered, with the blue area occupying the middle portion of the section. A vertical white line runs through the center, and a horizontal white line passes through the middle of the brain section.