ABA:70445311

VMH



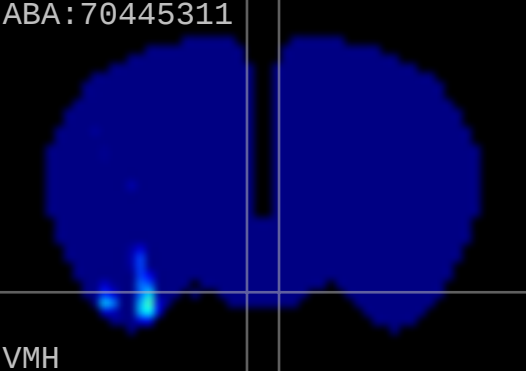

This image shows a coronal section of a brain with a fluorescence signal. The signal is predominantly blue, indicating low intensity, but features a distinct, brighter cyan-colored spot in the lower-left quadrant, which is labeled as the VMH (ventral medial hypothalamus). A white crosshair is centered on the image, with a vertical line passing through the bright spot and a horizontal line passing through the lower part of the brain section.