ABA:70546305

VMH



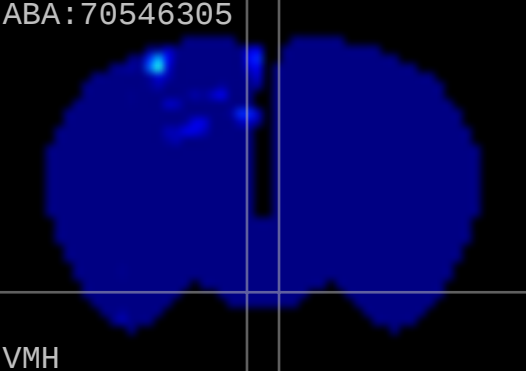

This is a fluorescence microscopy image of a brain section. The image is predominantly black, with a large, irregularly shaped blue region in the center. This blue region represents the VMH (ventral medial hypothalamus). Within this blue area, there are several small, bright blue spots, indicating areas of high fluorescence intensity. A vertical white line runs through the center of the image, and a horizontal white line runs across the middle, intersecting at the center of the blue region.