ABA:70598365

A anterior

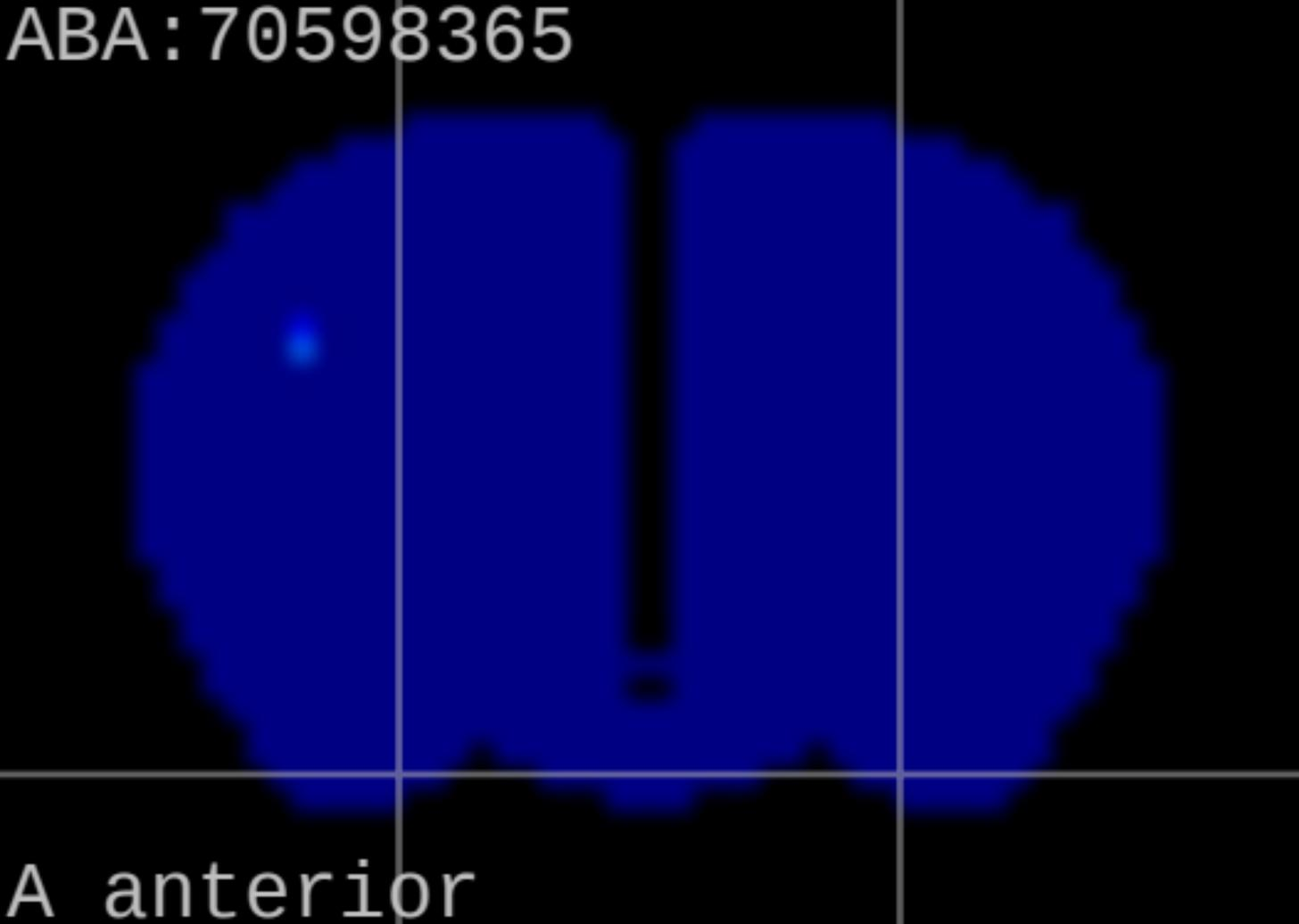

An axial brain scan image showing a cross-section of the brain. The image is predominantly black, with a large, irregularly shaped red region representing the brain tissue. A small, bright red spot is visible in the left hemisphere (viewer's right). A vertical white line runs through the center of the brain, and a horizontal white line runs across the bottom. The text 'ABA:70598365' is at the top, and 'A anterior' is at the bottom.