ABA:70946614

VMH



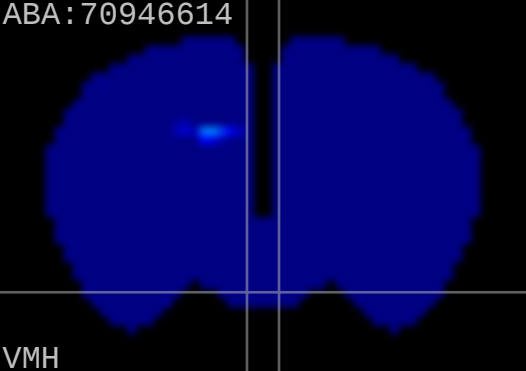

A coronal brain scan image showing a cross-section of the brain. The brain tissue is represented by a blue, textured area against a black background. A vertical white line runs down the center of the image, and a horizontal white line runs across the middle. In the upper left corner, the text 'ABA:70946614' is displayed. In the lower left corner, the text 'VMH' is displayed. A small, bright blue, elongated region is visible in the left hemisphere, near the center of the brain, possibly indicating a specific area of interest or a lesion.