ABA:71021168

DM



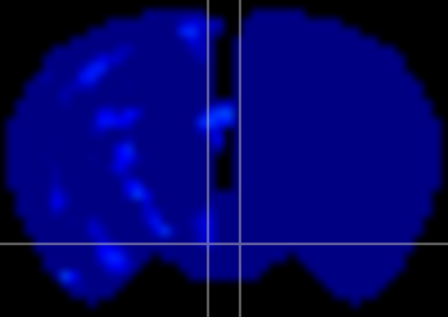

The image displays a coronal cross-section of a brain. The left hemisphere (viewer's left) features a complex, multi-lobed pattern of blue activation, with several distinct peaks and valleys. The right hemisphere (viewer's right) is predominantly a solid, uniform blue mass. A white crosshair is superimposed on the image, with its center at the midline between the two hemispheres. The background is black.