ABA:71023032

VMH

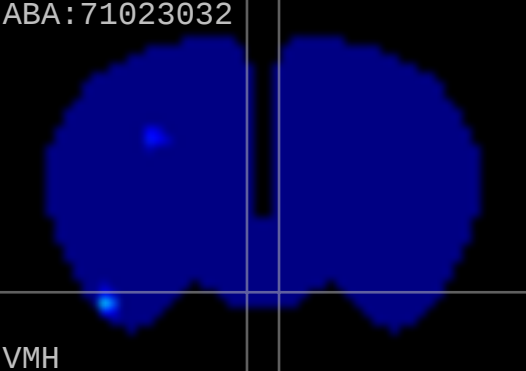

A coronal brain scan image, likely from a PET or SPECT study, showing a coronal section of a brain. The image is predominantly black, with a large, irregularly shaped blue region on the left side (patient's right hemisphere). This blue region represents an area of increased radiotracer uptake. The text 'ABA:71023032' is in the top left corner, and 'VMH' is in the bottom left corner. A white crosshair is centered on the image.