ABA:71250313

MD



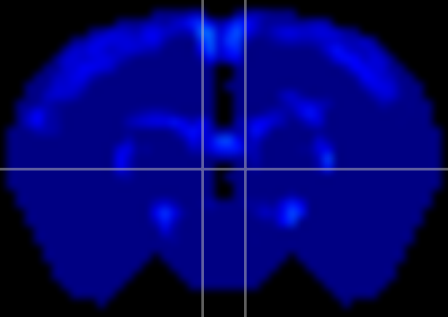

An axial brain scan image showing a cross-section of the brain. The image is predominantly blue, indicating a specific signal or activation. A vertical white line runs down the center, and a horizontal white line runs across the middle, intersecting at the center of the brain. The brain's internal structures, including the ventricles and surrounding tissue, are visible in a lighter blue shade against the darker blue background.